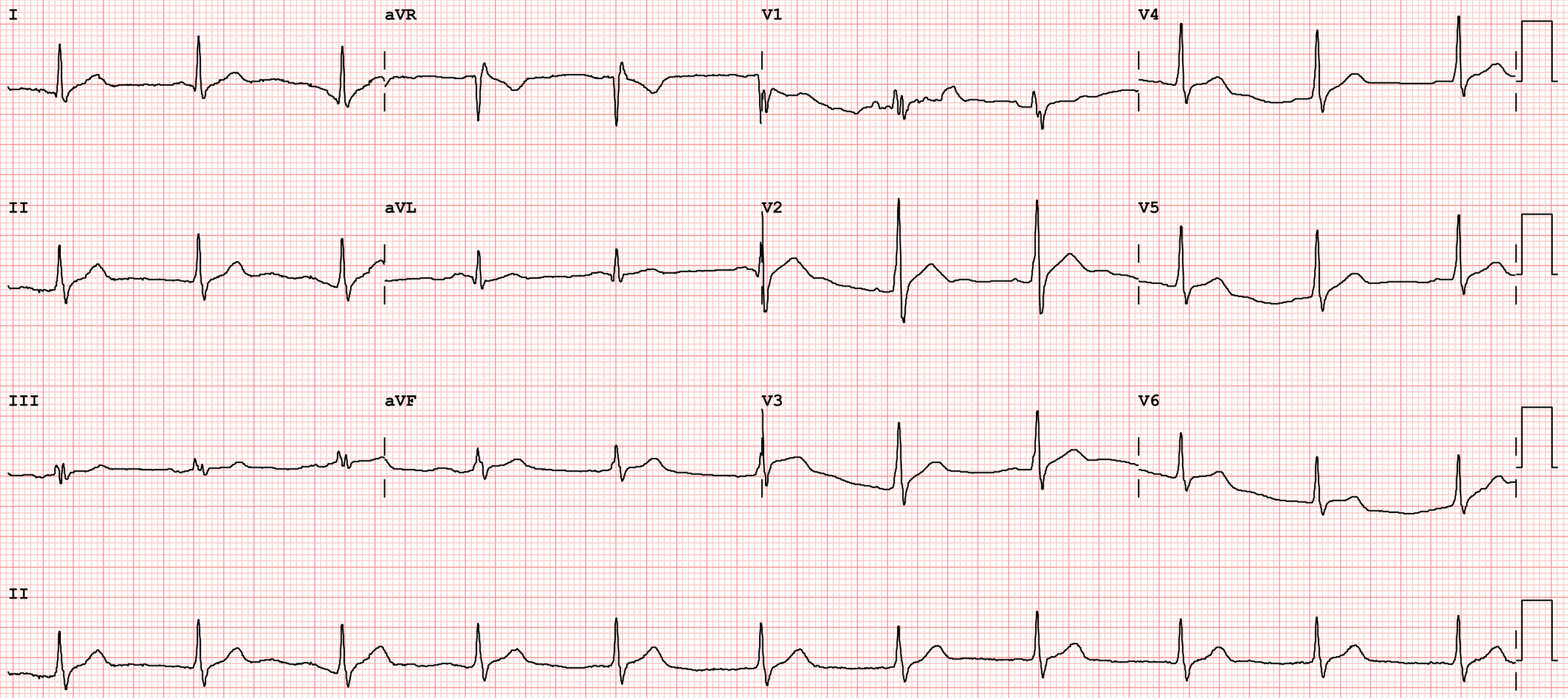
NARRAVULA RAJU 21/03/2024 11:15:37

28 Years Male SRINIVASA HEART CENTRE,HNK,WGL.

Rate	65	. SINUS RHYTHM.....normal P axis, V-rate 50- 99
RR	923	. BORDERLINE SHORT PR INTERVAL.....PR int <120mS
PR	112	. NONSPECIFIC INTRAVENTRICULAR CONDUCTION DELAY.....QRSd >115mS, not LBBB/RBBB
QRSD	115	. ST ELEV, PROBABLE NORMAL EARLY REPOL PATTERN.....ST elevation, age<55
QT	387	. BASELINE WANDER IN LEAD(S) V1,V3,V5,V6
QTcB	403	
QTcF	397	
--AXIS--		
P	-23	
QRS	37	
T	46	

- ABNORMAL ECG -

12 Lead; Standard Placement Unconfirmed Diagnosis



Device: Speed: 25 mm/sec Limb: 10 mm/mV Chest: 10.0 mm/mV F 60~ 0.15-150 Hz 100B CL P?